

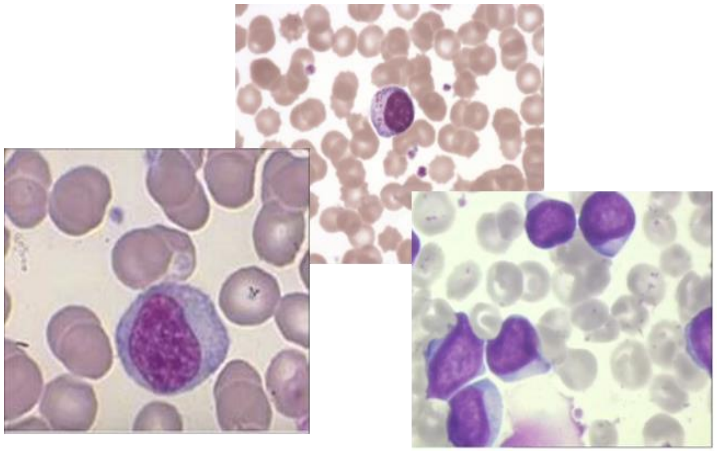
S.Fenu M.Veltroni

AIEOP
ASSOCIAZIONE ITALIANA EMATOLOGIA ONCOLOGIA PEDIATRICA

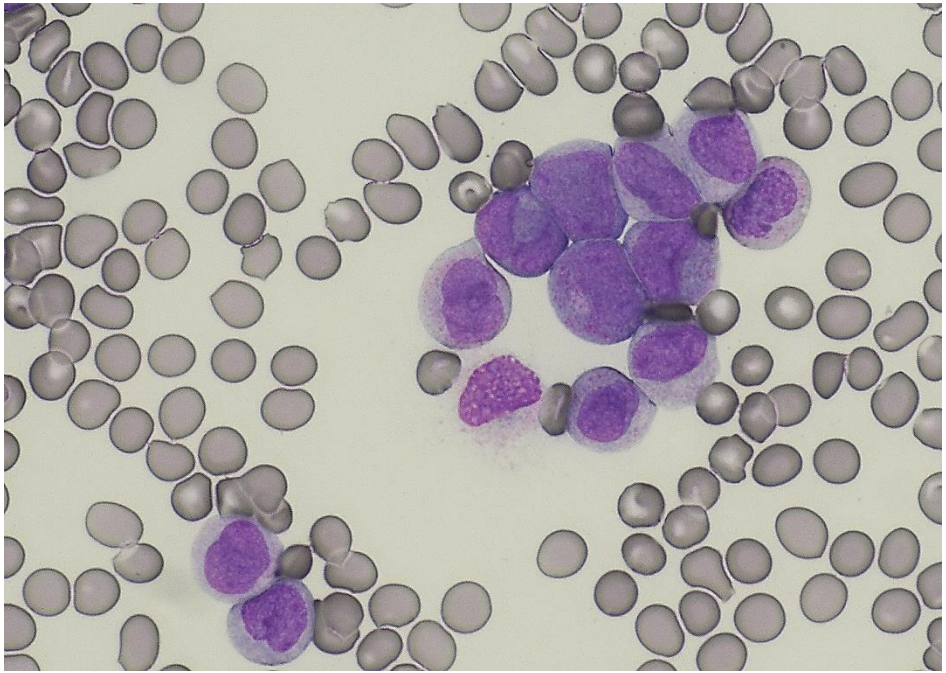
AIEOP
GIOVANI
LECCE, 12 ottobre 2026
HILTON GARDEN INN

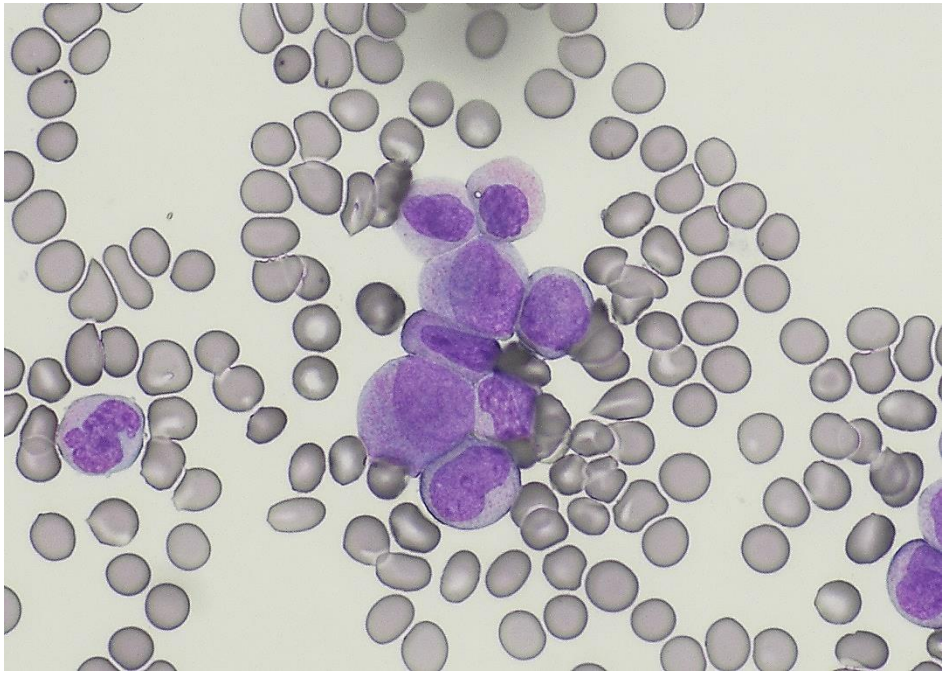
MORPHOLOGICAL TEST



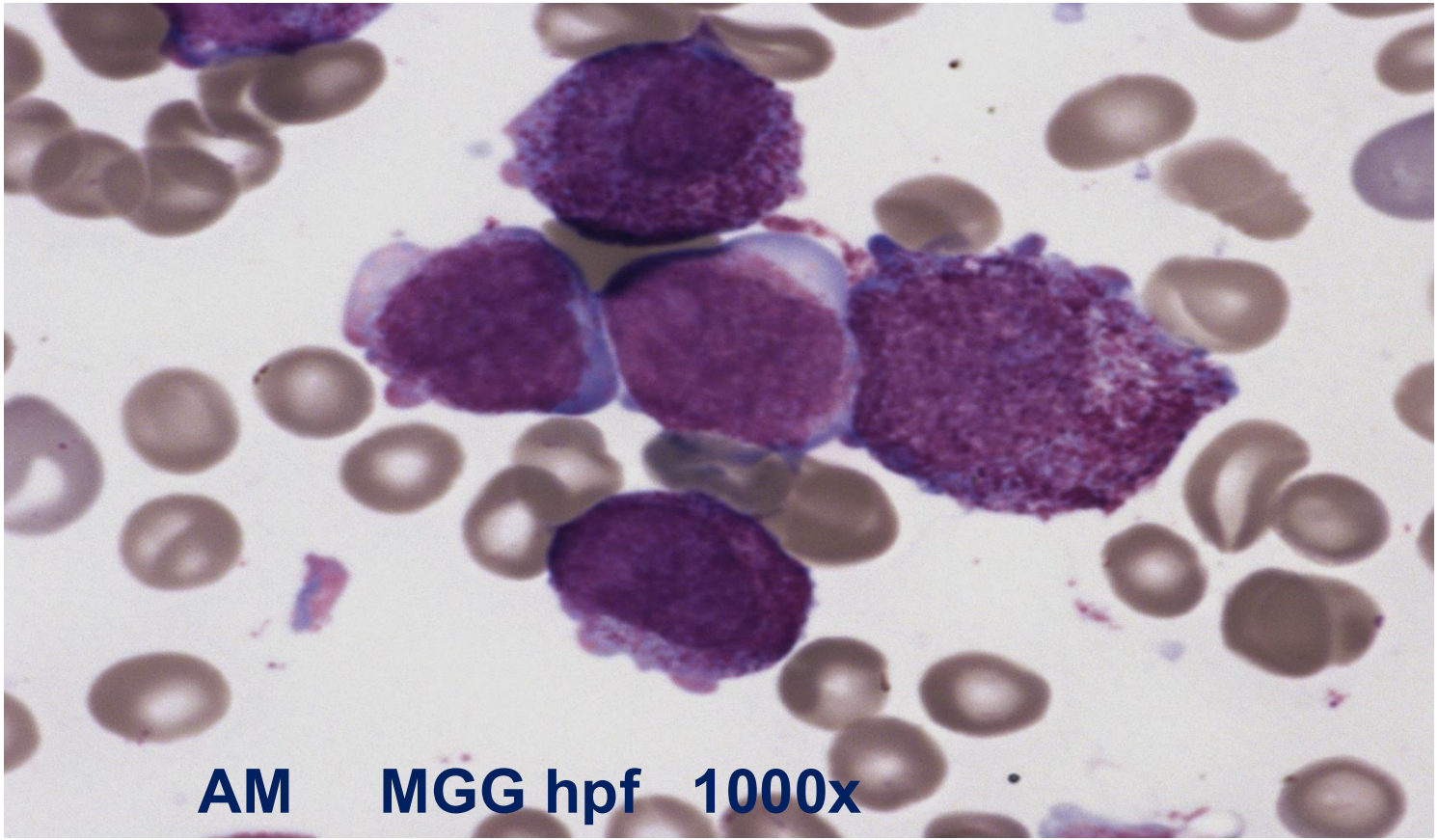


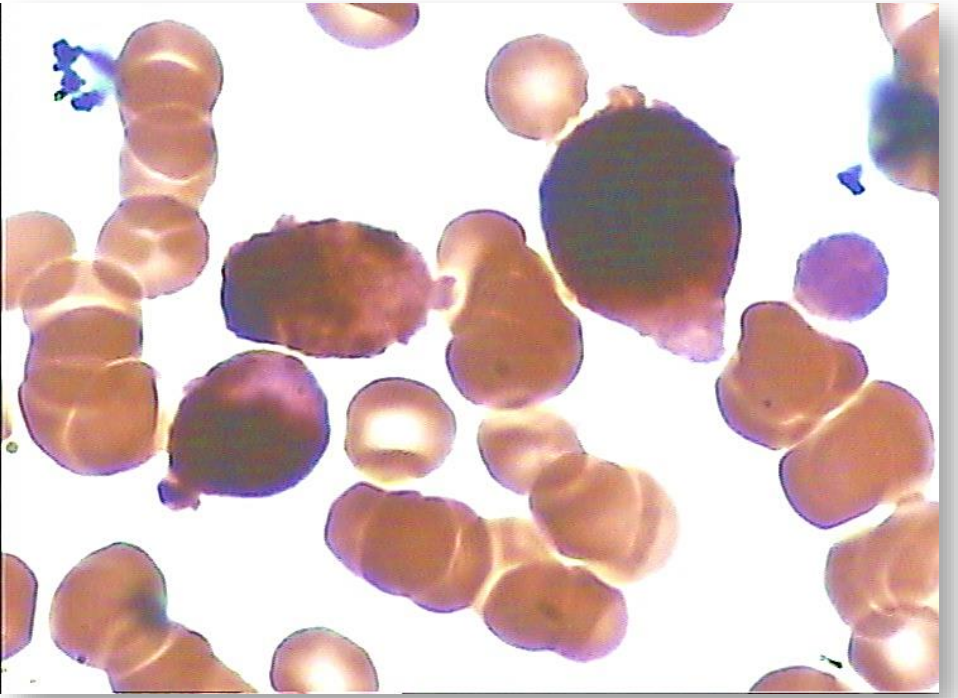


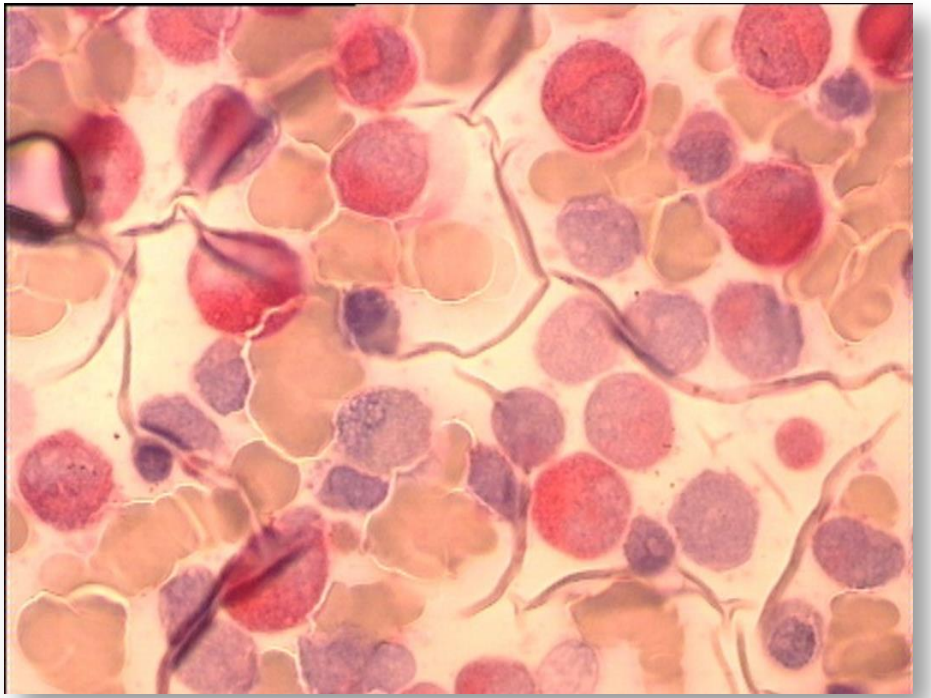




Svp MGG hpf 500x


AM MGG hpf 1000x

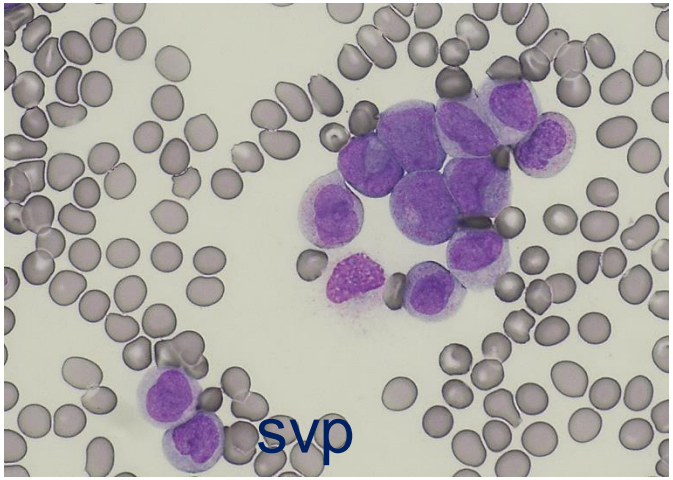


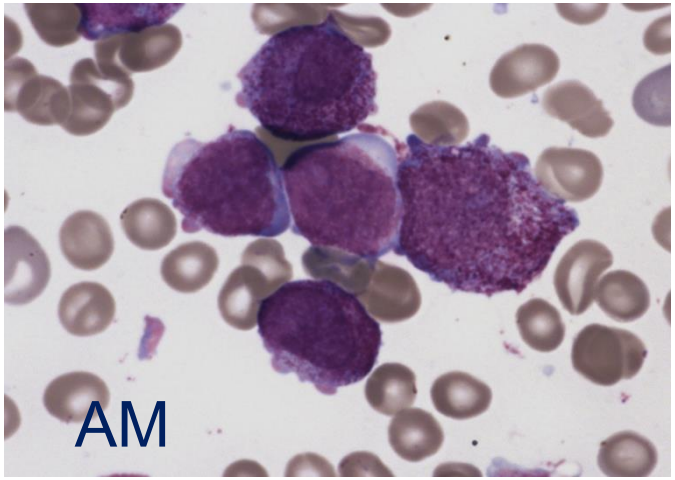


Mieloperossidasi (4 cloro 1 Naftolo) hpf 1000x
Blasti 90% ++++

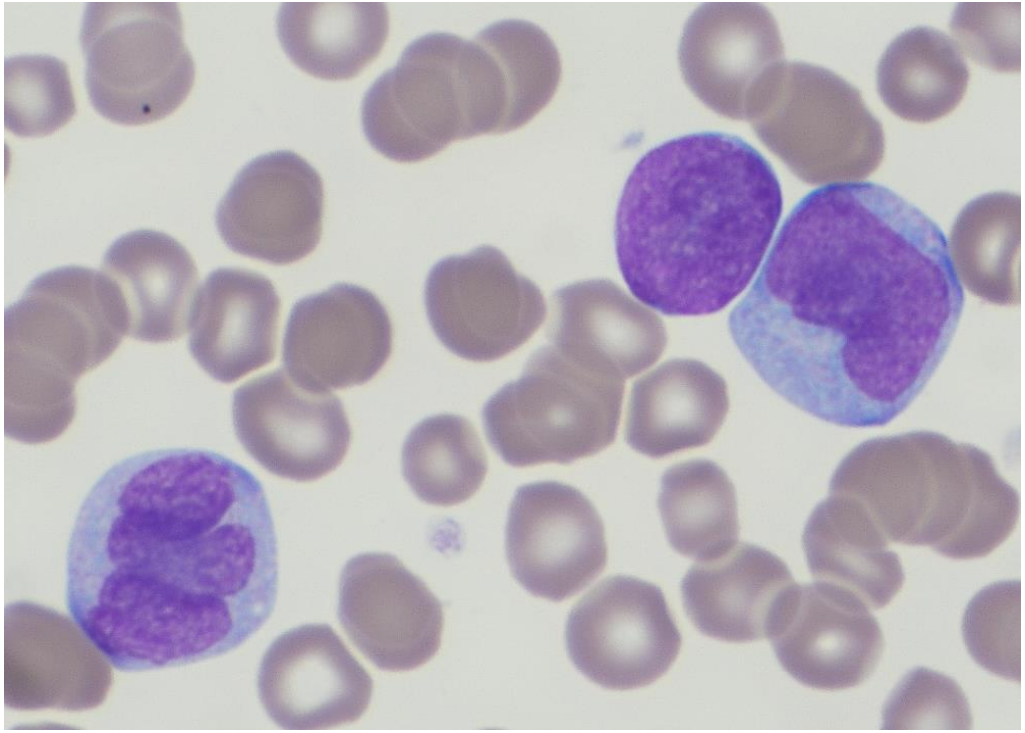
ASD cloro acetato esterasi hpl 1000X
Blasti 85% ++++

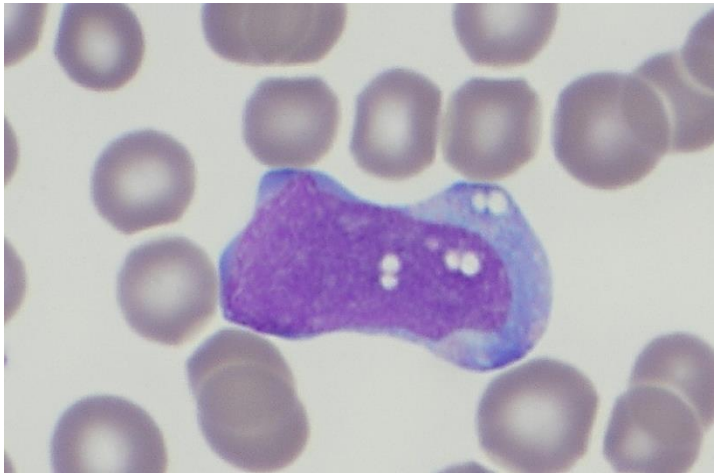
DIAGNOSI

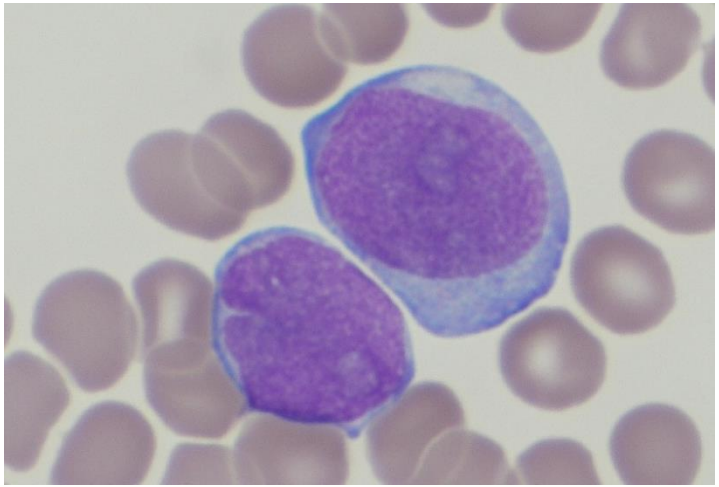




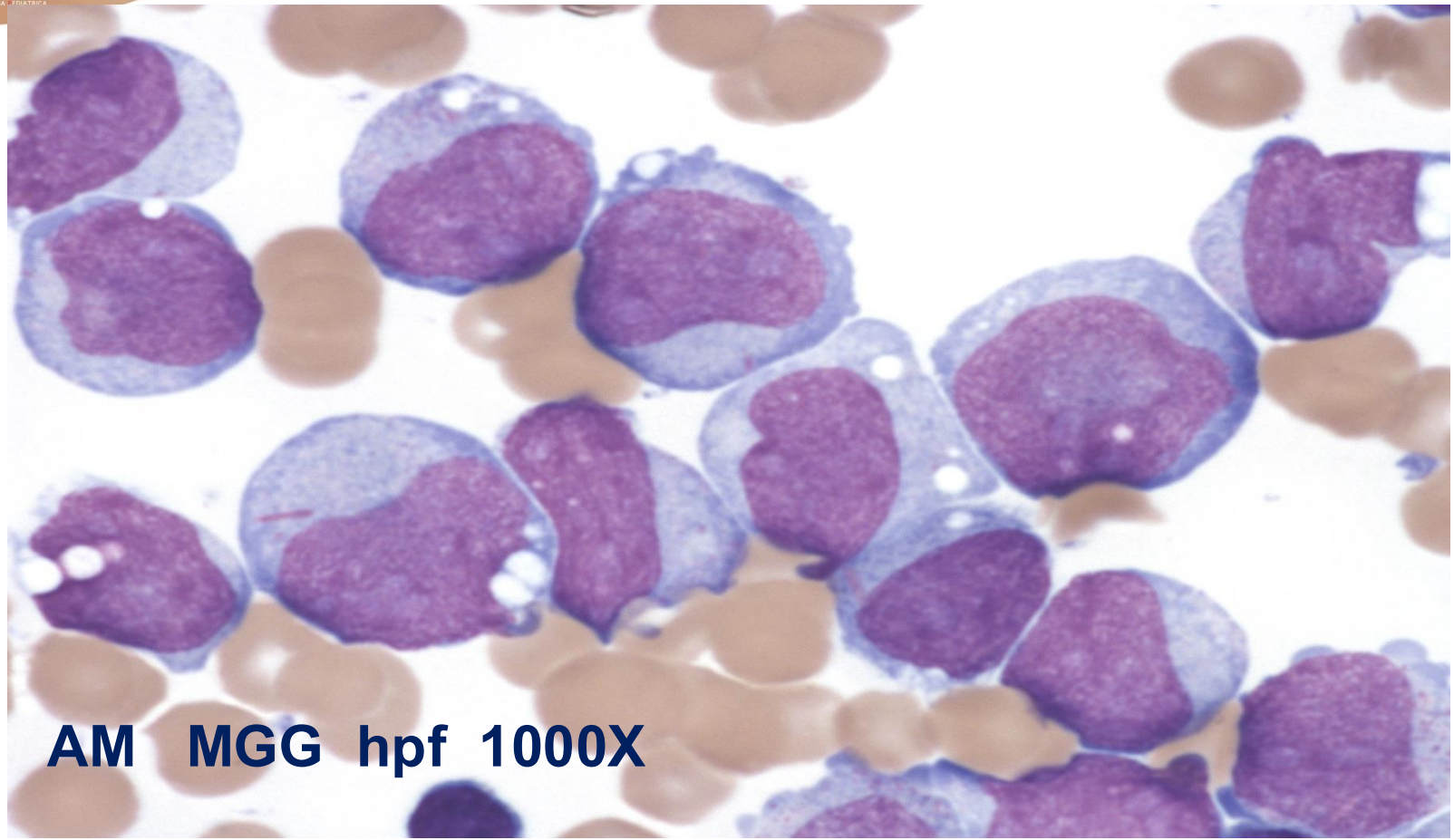
LEUCEMIA PROMIELOCITICA ACUTA Variante micro/ ipogranulare quota blastica >10%



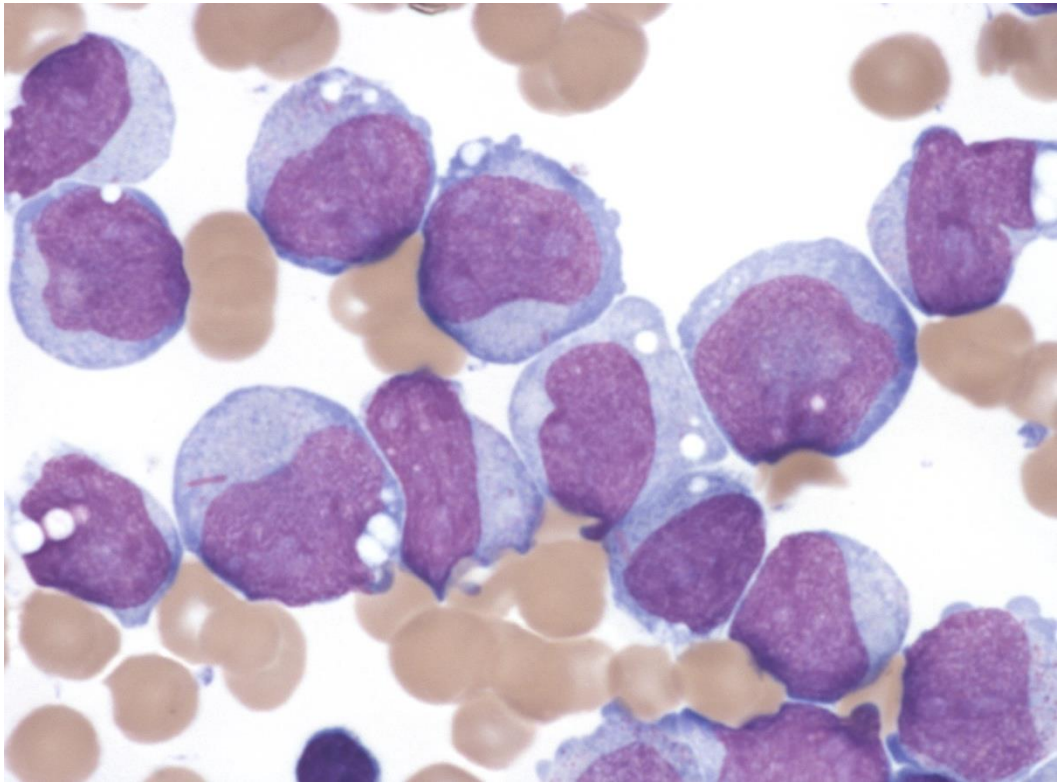




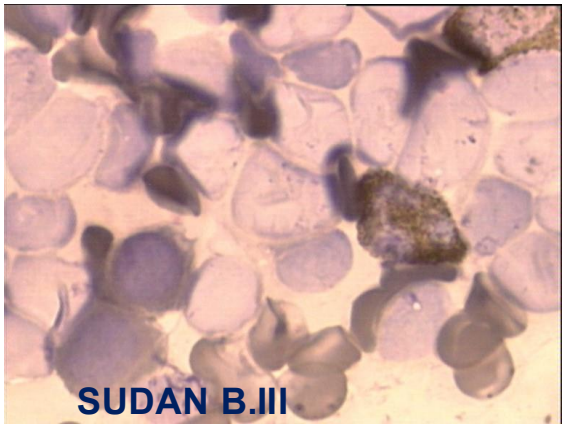
Svp MGG hpf 1000xf



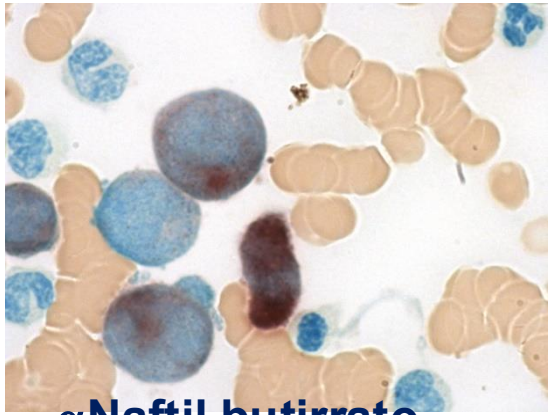
AM MGG hpf 1000X



AM MGG hpf 1000x

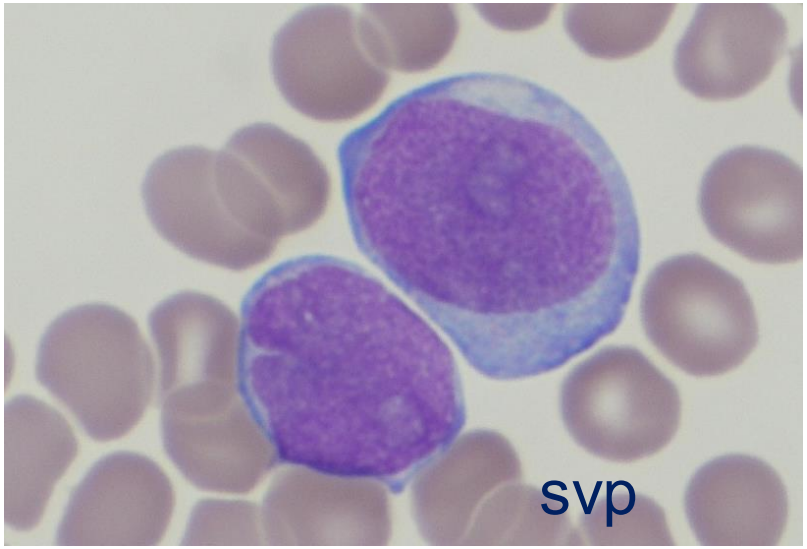


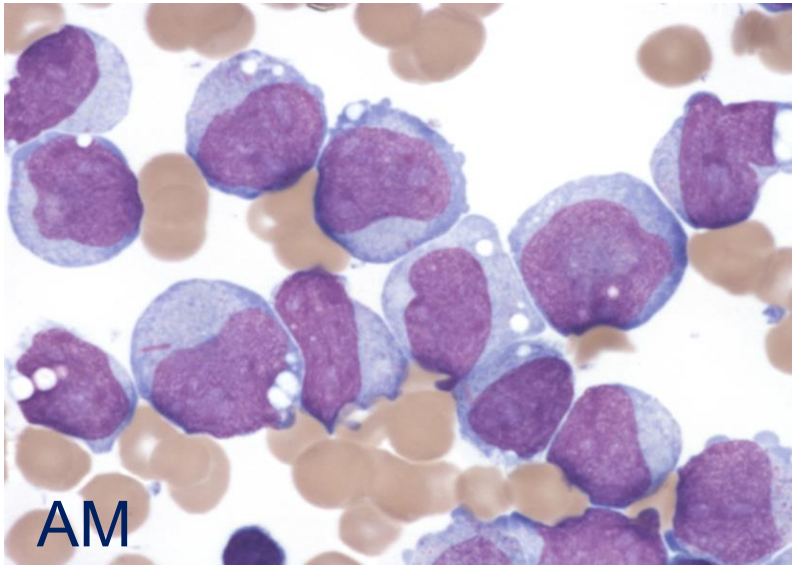
SUDAN B.III
Blasti Negativi



αNaftil butirrato
Blasti positivi 55% (+/-)

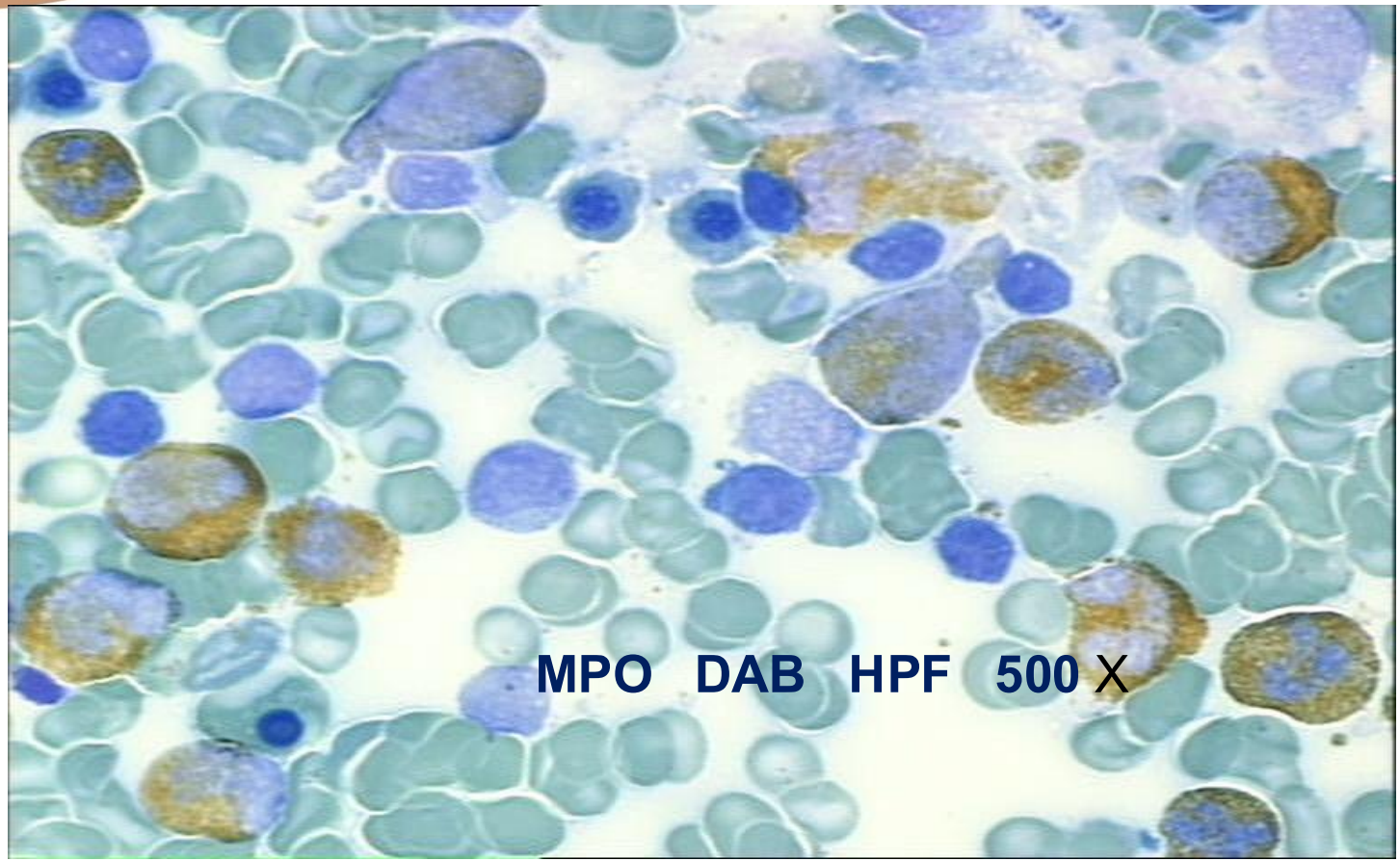
DIAGNOSI





Leucemia monocitica acuta NOS

Blasti >20%-→di cui 80% monoblasti + promonociti


MPO DAB HPF 500 X

GRAZIE

AIEOP GIOVANI

Prof B.Buldini
Dott.ssa M.Veltroni



Prof.R.Masetti

ER CONGRESSI

GRAZIE

